



6th practice: Immunohistochemistry, fluorescent microscopy

Basic Immunology

University of Pécs, Clinical Center Department of Immunology and Biotechnology Pécs

Direct immunohistochemistry practice

Steps of the practice:

- 1. Isolation of murine spleen, tissue section and fixation. (already done)
- 2. Inhibition of **endogenous peroxidase** enzyme activity with phenylhydrazine (**POISONOUS**) dissolved in PBS for 10 minutes.
- 3. Wash with PBS for 2x2 minutes. (PBS: phosphate buffered saline)
- **4.** Block non-specific protein binding sites with 5% BSA-PBS solution of 10 minutes. (BSA: bovine serum albumin)
- 5. Label the **antigen** (murine Thy-1, T cell marker) with HRP-conjugated anti- mouse Thy-1 **monoclonal antibody** for 30 minutes.
- 6. Wash with PBS for 3x2 minutes.
- **7.** Add the chromogen (AEC: amino ethylcarbazole, POISONOUS) in the presence of hydrogen peroxide (substrate) dissolved in 0,1 M Na-acetate buffer. (pH 5.2)
- 8. View the tissue slides with a microscope.

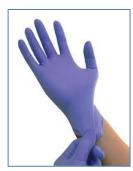

WEAR GLOVES!

Immunohistochemistry 1.

1. Why is it called "histo"? \rightarrow histology (you have already seen such tissue slides)

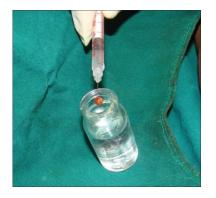

1. Obtaining a tissue sample

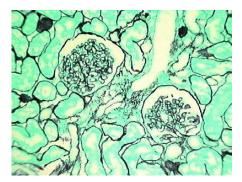

Glomeruli (Gömöri's silver impregnation)



2. Cutting sections of the tissue

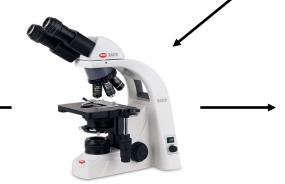

4. Examining the slide under a microscope



3. Staining of the slides

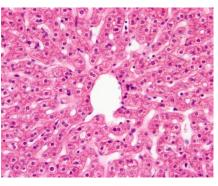

Liver (H&E staining)

Immunohistochemistry 2.

- 2. Why is it called "histochemistry"?
 - Amalyzes the chemical composition of tissues.^[1.]
 - E.g. in the case of H&E staining:
 - hematoxylin → binds to acidic molecules ("basophilic" e.g. DNA in the cell nucleus)
 - eosin → binds to basic molecules ("eosinophilic" e.g. proteins in the cytoplasm, collagen in the extracellular matrix, etc.)
- 3. Why is it called *"immuno*histochemistry" (IHC)?
 - It is based on the antibody-antigen reaction.
 - Goal: Detection of an antigen in the tissue with the use of an antigen-specific antibody. (on the cell surface, inside the cells or in the extracellular space)
 - The antibody-antigen reaction is undetectable on its own, but can be visualized by conjugating reporter molecules to the antibodies. (see in the previous practice)
 - In the case of enzyme immunohistochemistry the reporting molecule is an enzyme which turns the chromogen to an insoluble and colored end-product that can be visualized under the microscope once the chromogen and the substrate of the enzyme were added.
 - In the case of fluorescent IHC the reporting molecule is a fluorochrome. (see later)

Enzyme immunohistochemistry

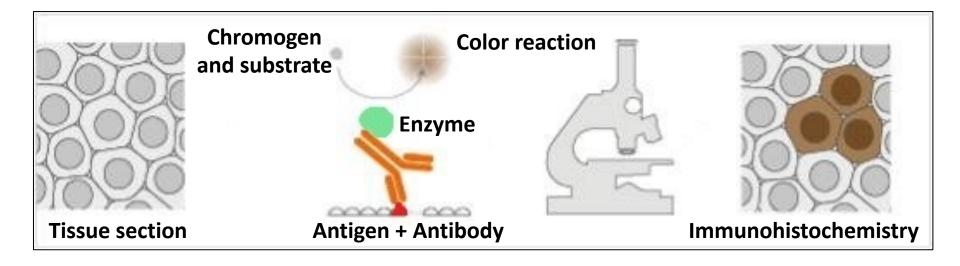

Frequently used enzymes:



- 1. HRP = Horseradish peroxidase
- 2. ALP = alkaline phosphatase

Their most widely-used chromogens:

- DAB (diaminobenzidine)
- AEC (amino ethylcarbazole)

• NBT (nitro blue tetrazolium)

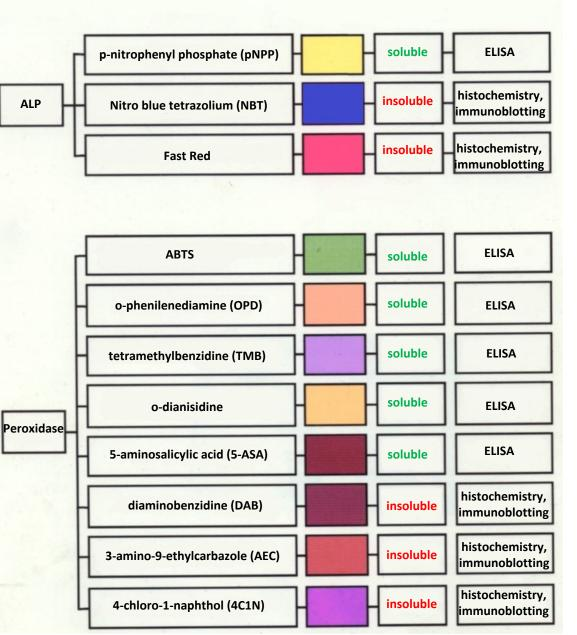

It is important to consider whether the **end-product** of the chromogen is **soluble or insoluble**:

- In case of enzyme IHC the endproduct **must be insoluble**, otherwise it will diffuse away. An insoluble end-product will stay at the site of the reaction allowing the visualization of antigen-antibody reaction under the microscope.
- In case of ELISA a chromogen with a soluble end-product must be chosen. (see later)

Direct or indirect?

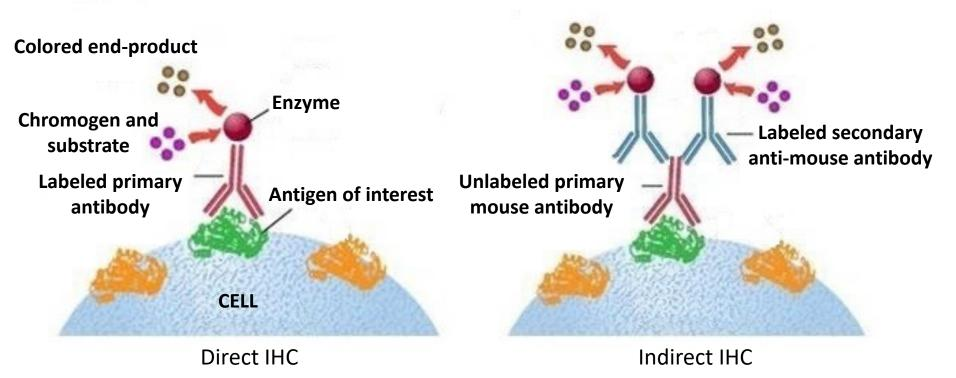

The **indirect method** is usually preferred for enzyme IHC because it has several advantages (although is more time-consuming):^[2.]

- The signal is stronger. (This is especially useful when the antigen can be found in low amounts in the tissues.)
- It is **cheaper** in the long run. (The very same labeled secondary antibody can be used for the detection of various primary antibodies. Labelled antibodies are usually more expensive)

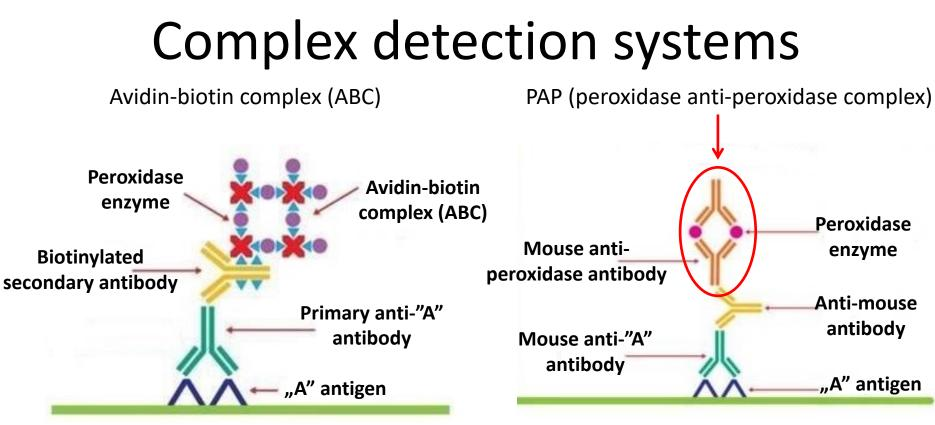

The biotin-avidin bond is the strongest known non-covalent interaction between a protein and its ligand. The enzyme is bound to biotin and the avidin will crosslink the biotinylated antibody and the biotinylated enzymes forming large enzyme complexes.^[3.] Benefit: **Signal amplification**

Animals are immunized with peroxidase enzyme, then anti-peroxidase antibodies are purified from the serum of the animal. They add both the peroxidase and anti-peroxidase antibodies which will form complexes. (PAP)^[4.] Benefit: **Signal amplification**

Inhibition of endogenous peroxidase

- Why is it necessary?
 - − Several cell types contain peroxidase. Do you remember? \rightarrow e.g. **respiratory burst** in the myeloid WBCs (e.g. neutrophils, monocytes/macrophages \rightarrow 2nd practice)
 - Their enzymes will also transform the substrate. → non-specific background
- The endogenous peroxidase must be inhibited before adding the labeled antibody.^[5.]

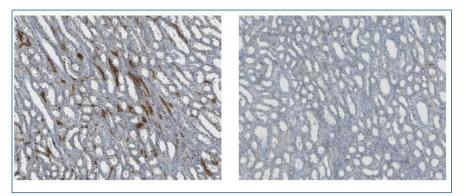

Activity of endogenous No non-specific signal peroxidase in the kidney

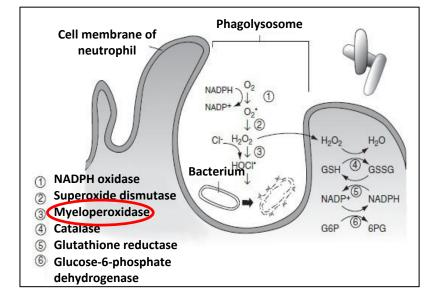

Main inhibitors:^[6.]

- Phenylhydrazine
- Hydrogen peroxide
- Azide

Blocking

- Why is it necessary?
 - Although the antigen-antibody reaction is specific, non-specific protein-protein interactions can also occur between the antibodies and proteins in the tissues.
 (see on next slide) → non-specific background
- Non-specific binding sites should be blocked before adding the antibody. Several
 protein solutions can be used for blocking depending on the tissue and the used
 antibody, such as:^[7.]

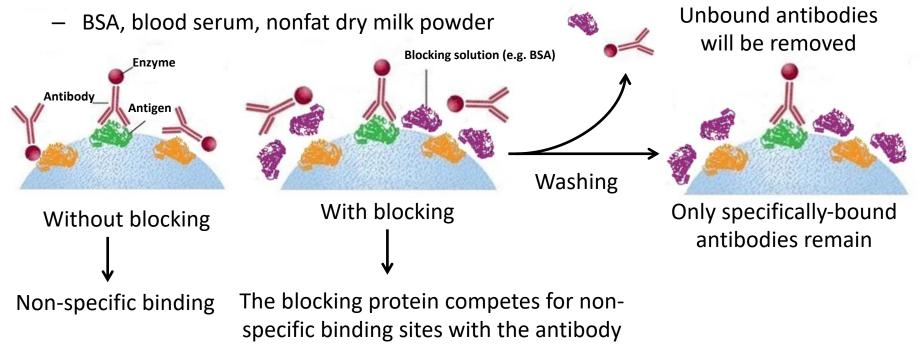

Non-antigen-specific protein-protein interactions

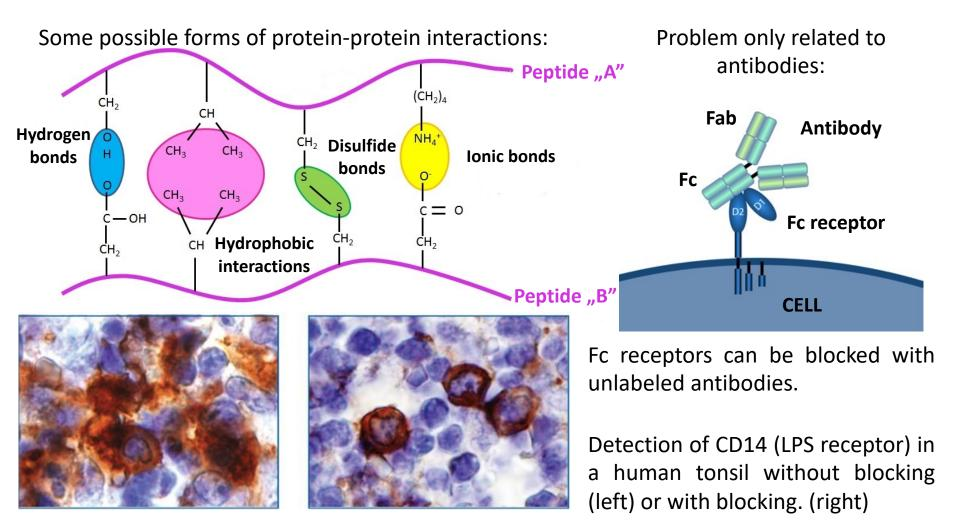

Double staining

• Only one antigen can be detected in the tissue with the use of classical enzyme IHC. If more than one antigen needs to be detected, they must create additional tissue sections and stain them with different antibodies. E.g.:

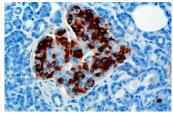

1. section : anti-insulin

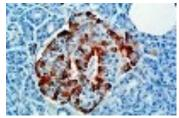

2. section: anti-glucagon

One possibility is the use of double staining. → They add 2 types of antibodies each conjugated with a different enzyme which will create different color reactions that can be distinguished.

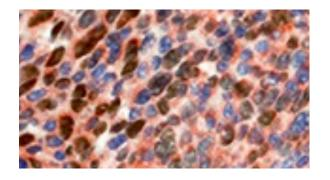

An example of double staining in a human prostate cancer tissue. p53 was detected by a **brownish color** (DAB) while AIF (apoptosis-inducing factor) is marked by the **reddish color** reaction (Fast Red) in the same tissue section.^[9.]

The clinical significance of IHC

- 1. Some pathological conditions cannot be distinguished solely by their morphological appearances. Detecting markers that are specific to certain diseases are of great importance for **diagnosing** them. (see in pathology next year)
- 2. The presence or absence of certain markers have **prognostic significance** and can influence the therapy of the patient.

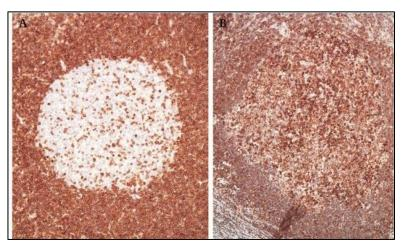

Detection of the anti-apoptotic Bcl-2 in a normal follicle (left) and in follicular lymphoma. (right)

Detection of HER2 in breast cancer:

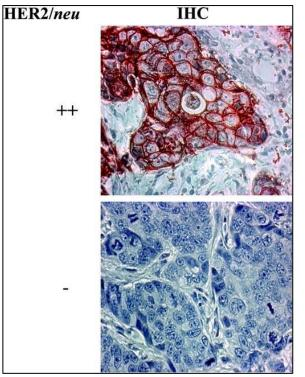

The cancer cells of the upper patient show high levels of HER2 expression making the patient a possible candidate for Herceptin[®] treatment.^[8.] The cells of patient below do not express HER2.

Immunofluorescent staining

• Several different antigens can be detected in the same sample simultaneously with the use of antibodies labeled with different fluorochromes.^[10.] (e.g. fluorescent microscopy, flow cytometry, see later)

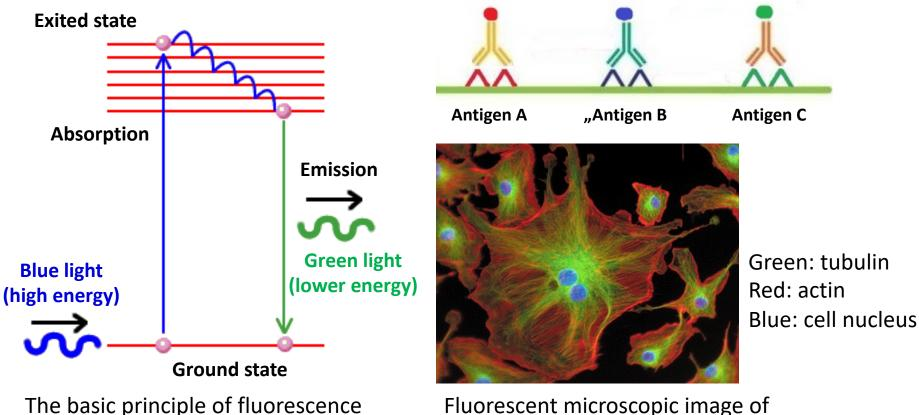

Fluorescent microscopic image of endothelial cells

Red fluorochrome Blue fluorochrome

Green fluorochrome

The clinical significance of fluorescent microscopy

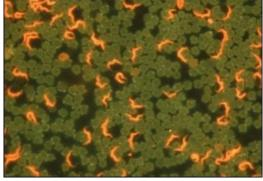

Parasites (*Trypanosoma*) in the peripheral blood of a patient stained with an antibody that had an orange fluorochrome attached to it. (Acridine Orange)

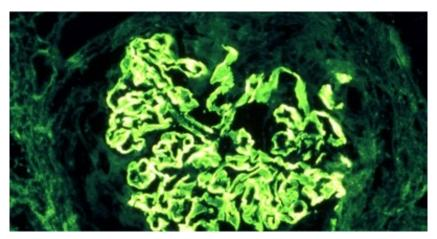

Linear deposition of IgG along the glomerular basal membrane of a patient with Goodpasture syndrome. (see later)

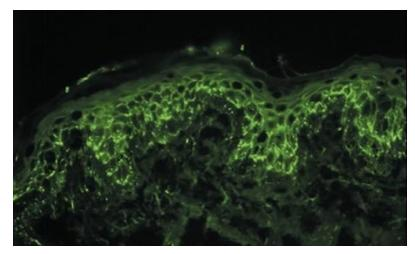

Intercellular (=between cells) deposition of IgG in the epidermis of the skin in a patient with pemphigus vulgaris. (see later)

Confocal microscopy

- Ordinary microscopes: They provide of a summed • image of the entire volume of the section (similar to classic X-rays)
- Confocal microscopes: They create an image of a very ٠ thin optical section only.^[11.] (similar to CTs)

Ordinary:

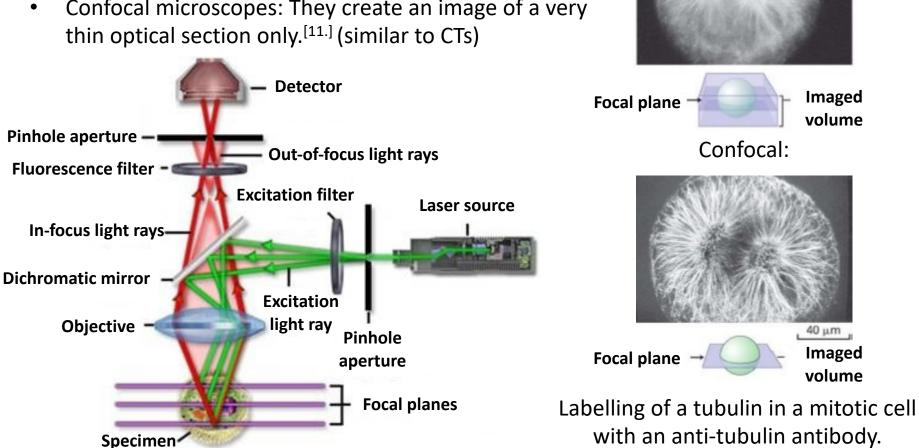

Confocal microscopy

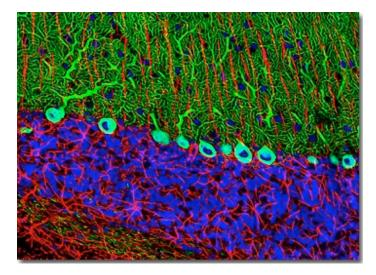

Rat cerebellum

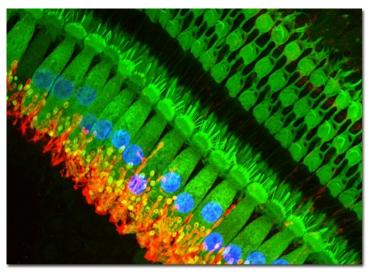

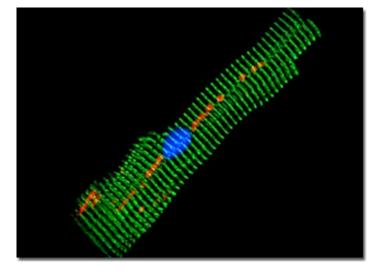

Heart muscle

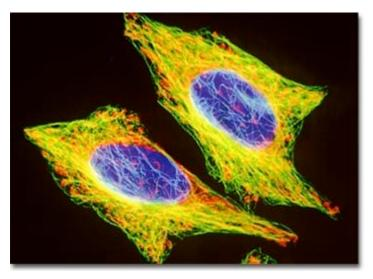

Organ of Corti

HeLa cells

Detecting colocalization

Green: glucocorticoid receptor

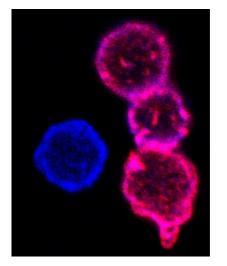

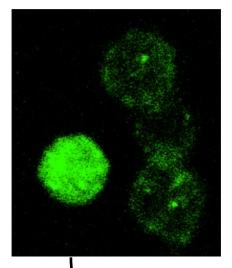

Red: mitochondrion

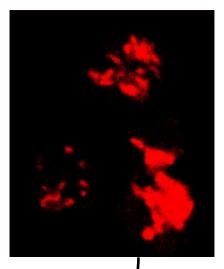

Blue: CD4 Reddish: CD8 Purple: CD4/CD8 double positive

DP (double positive): Immature T cell precursor expressing both CD4 and CD8, see later

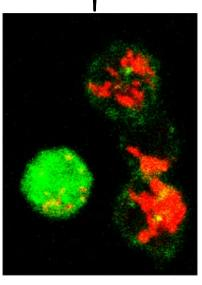

Yellow: GR+mitochondria

Super-resolved fluorescent microscopy

In the range of 20-50 nanometers \rightarrow protein complexes^[12,13.]

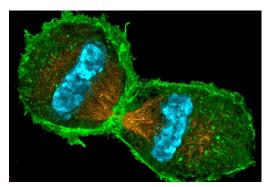

Two mouse cells in telophase Orange: tubulin Green: actin Blue: chromatin

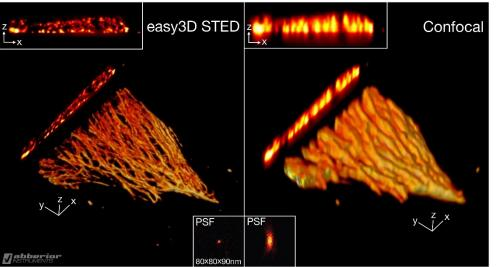

Comparison of the resolution of confocal (right) and superresolved STED microscopy (left) on microtubules.



Eric Betzig



Stefan W. Hell



.

William E. Moerner

Were awarded the 2014 Nobel Prize in Chemistry: "for the development of superresolved fluorescence microscopy."^[14.]

What you should see in the section:

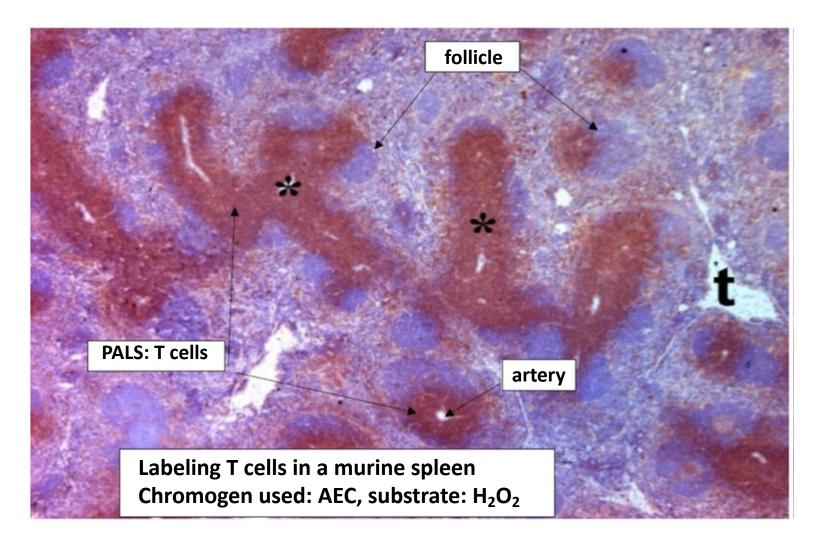

Tissue distribution of lymphocytes

	Peripheral blood	Lymph nodes	Spleen
Th cells	50-60%	50-60%	35-40%
Tc cells	20-25%	15-20%	10-15%
B cells	10-15%	20-25%	40-45%
NK cells	≈10%	Very few	≈10%

References 1.

- 1. Pellicciari C¹: **Histochemistry as an irreplaceable approach for investigating functional cytology and histology.** *Eur J Histochem.* 2013 Dec 19;57(4):e41. doi: 10.4081/ejh.2013.e41.
- 2. Chen X¹, Cho DB, Yang PC: **Double staining immunohistochemistry.** *N Am J Med Sci.* 2010 May;2(5):241-5. doi: 10.4297/najms.2010.2241.
- 3. Bratthauer GL¹: **The avidin-biotin complex (ABC) method and other avidin-biotin binding methods.** *Methods Mol Biol.* 2010;588:257-70. doi: 10.1007/978-1-59745-324-0_26.
- 4. Bratthauer GL¹: **The peroxidase-antiperoxidase (PAP) method and other all-immunologic detection methods.** *Methods Mol Biol.* 2010;588:243-55. doi: 10.1007/978-1-59745-324-0_25.
- 5. Liu G¹, Amin S, Okuhama NN, Liao G, Mingle LA: A quantitative evaluation of peroxidase inhibitors for tyramide signal amplification mediated cytochemistry and histochemistry. *Histochem Cell Biol.* 2006 Aug;126(2):283-91. Epub 2006 Mar 1.
- 6. Li CY¹, Ziesmer SC, Lazcano-Villareal O: **Use of azide and hydrogen peroxide as an inhibitor for endogenous peroxidase in the immunoperoxidase method.** *J Histochem Cytochem.* 1987 Dec;35(12):1457-60.
- 7. Buchwalow I¹, Samoilova V, Boecker W, Tiemann M: **Non-specific binding of antibodies in immunohistochemistry: fallacies and facts.** *Sci Rep.* 2011;1:28. doi: 10.1038/srep00028. Epub 2011 Jul 1.
- 8. Figueroa-Magalhães MC¹, Jelovac D¹, Connolly RM¹, Wolff AC²: **Treatment of HER2-positive breast cancer**. *Breast.* 2014 Apr;23(2):128-36. doi: 10.1016/j.breast.2013.11.011. Epub 2013 Dec 19.
- 9. Abcam.com: **Perfect for immunohistochemistry (IHC): the third RabMAb® advantage** (http://www.abcam.com/primary-antibodies/perfect-for-immunohistochemistry-ihc-the-third-rabmabadvantage)
- 10. Sanderson MJ¹, Smith I², Parker I², Bootman MD³: **Fluorescence microscopy.** *Cold Spring Harb Protoc.* 2014 Oct 1;2014(10):pdb.top071795. doi: 10.1101/pdb.top071795.

References 2.

- 11. Nwaneshiudu A¹, Kuschal C, Sakamoto FH, Anderson RR, Schwarzenberger K, Young RC: Introduction to confocal microscopy. *J Invest Dermatol.* 2012 Dec;132(12):e3. doi: 10.1038/jid.2012.429.
- 12. Betzig E¹, et al.: **Imaging intracellular fluorescent proteins at nanometer resolution.** *Science.* 2006 Sep 15;313(5793):1642-5. Epub 2006 Aug 10.
- 13. MacDonald L¹, Baldini G, Storrie B: **Does super-resolution fluorescence microscopy obsolete previous microscopic approaches to protein co-localization?** *Methods Mol Biol.* 2015;1270:255-75. doi: 10.1007/978-1-4939-2309-0_19.
- 14. NoblePrize.org: **The Nobel Prize in Chemistry 2014** (http://www.nobelprize.org/nobel_prizes/chemistry/laureates/2014/)